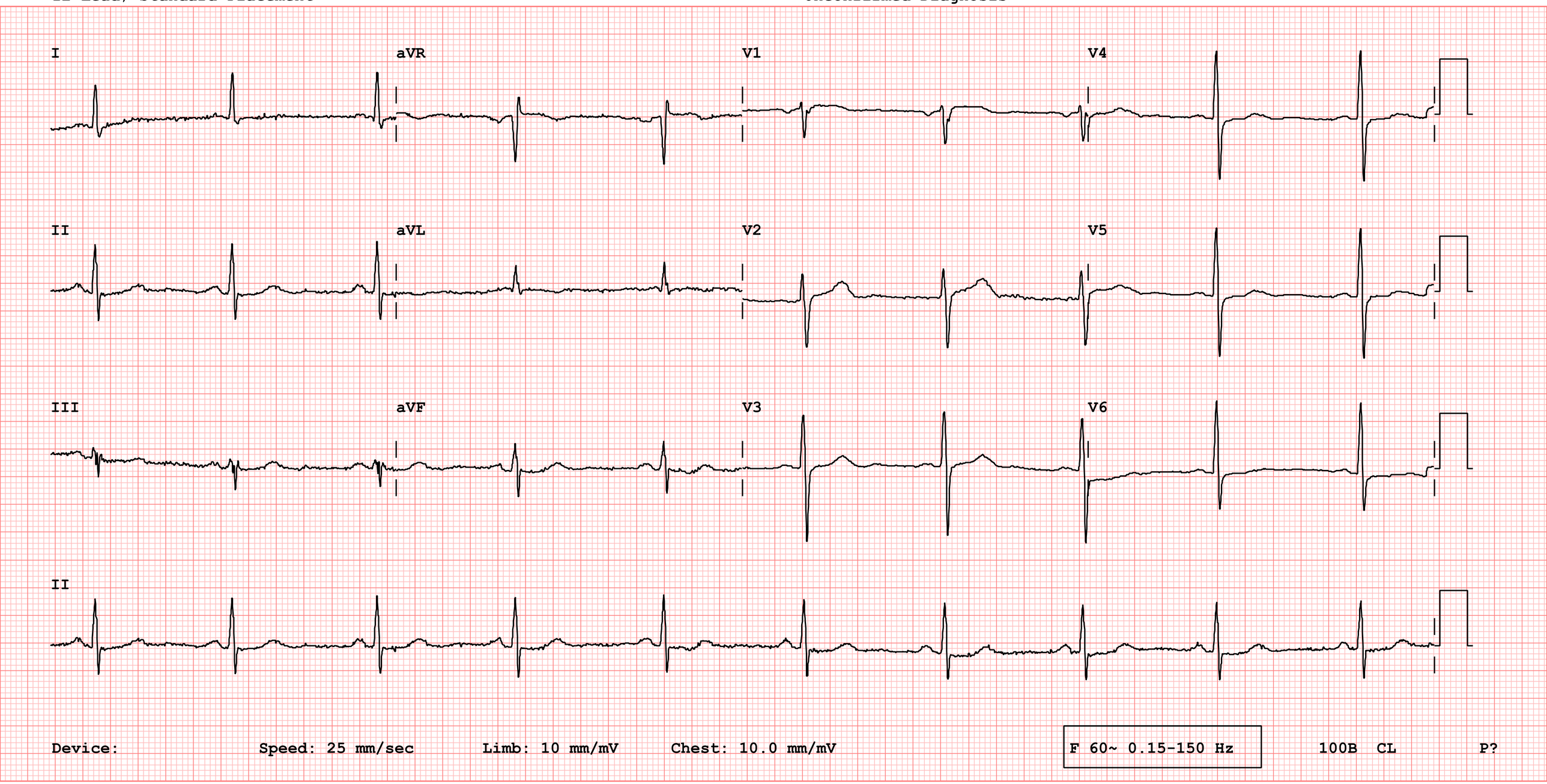
VARIKUPPALA VENKATAIAH 10/10/2020 11:28:57

60 Years Male SRINIVASA HEART CENTRE,HNK,WGL.

Rate	59	. SINUS RHYTHM	normal P axis, V-rate 50- 99
RR	1017	. PROBABLE LEFT ATRIAL ENLARGEMENT	P >50mS, <-0.10mV V1
PR	162	. BORDERLINE T ABNORMALITIES, LATERAL LEADS	T flat/neg, I aVL V5 V6
QRSD	96		
QT	425		
QTcB	421		
QTcF	423		
--AXIS--			
P	46		
QRS	30		
T	75		

- BORDERLINE ECG -

12 Lead; Standard Placement Unconfirmed Diagnosis



Device: Speed: 25 mm/sec Limb: 10 mm/mV Chest: 10.0 mm/mV F 60~ 0.15-150 Hz 100B CL P?